Volume 07, Issue 28

Scoliosis #2



Hi, I'm Dr. Kukurin and you are receiving this newsletter as a free gift from my office. We spend a lot of time working on this publication. I'm sure you will enjoy it. I welcome any feedback from you.

Journal of Rapid Pain Relief

Effective Home Remedies that Doctors Give Their Patients

ASBE, Shift Therapy, Hitch Exercise, Axial Rotation resistance training, spinal weighting and ischial lift therapy are among the growing number of manual therapies promising non-surgical reduction of scoliosis curvatures.

It used to be that exercise, rehab and other forms of conservative therapy were scoffed at in terms of treating scoliosis. Even todav most orthopedists have two forms of treatment for kids with scoliosis: bracing and/or surgery. Thankfullv there is growing evidence that specific targeted exercise and rehabilitation may be effective in arresting or even reversing the spinal curvature seen in scoliosis. I had the opportunity to correspond with Dr. Maruyama an orthopedic surgeon from Japan. Dr. Maruyama developed a set of specific exercises that reduced scoliotic curves. They are about as effective as bracing children. In conversing with Dr. Maruyama and learning about his methods, I found that they were similar to many of the maneuvers we have used to treat our patents with scoliosis. Even more recently a study was published that confirmed the use of spinal weighting to reduce scoliotic curves, something we have been doing for years. A new form of deep tissue massage therapy also looks like a promising addition to the nonsurgical treatment of spinal curves. This means that the barbaric days of braces and surgical rods may be nearing an end.



Dr. Kukurin reviews a patient's MRI scan

This issue: *Alternative Medicine Info* to help people suffering from **Scoliosis: Results!!**

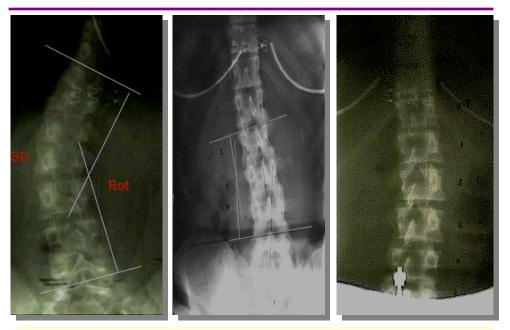

Progressive diminution of a 32 year old women's scoliosis under care in our office. Initial radiographs *left*, intermediate radiography *center* and at discharge *right*.

Reduction of scoliosis in a 28 year old nurse from 31 degrees to 16 degrees after care in our office.

Some of the modern methods of spinal correction are as simple a sitting on a wedge. Others involve head, shoulder and/or hip weighting. More and more specialized exercises are being developed to reduce spinal curves and even specific deep tissue massage seems to be effective in reducing spinal deformity.

The results can be amazing. The radiographs on the right demonstrate a substantial reduction in spinal curvature after a course of chiropractic spinal correction.

Results like these, seen in individual offices, are being

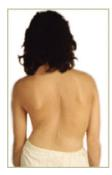

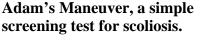

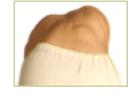

As the patient bends forward to touch her toes, an obvious rib hump appears if a significant scoliosis is present. Smaller spinal curves are much more difficult to detect. If you are concerned that you may have a spinal curvature, call me today and get checked. ~ Dr. Kukurin

If your child has a spinal curvature or you suspect a child that you know might be developing a spinal curve...schedule an appointment with us today so we can discuss the exciting new developments in scoliosis correction.

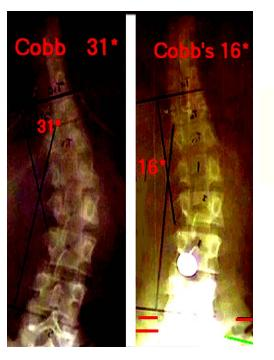

confirmed by large randomized studies. This is great news for kids with curved spines and their parents.

"A 50% reduction in this patient's scoliosis occurred after 90 days of chiropractic spinal corrective care in my office"



Kukurin Chiropractic, Acupuncture and Nutrition 2415 Sarah St. Pittsburgh, PA 15203 ~ 412-381-4453 ~ 412-481-3420(fax) kcann.pgh@gmail.com ~ www.alt-compmed.com ~ www.kcpgh.com



George W. Kukurin DC DACAN



Jason S. Franchi DC

References used in this article

1. Conservative treatment for adolescent idiopathic scoliosis: can it reduce the incidence of surgical treatment? Pediatr Rehabil. 2003 Jul-Dec;6(3-4):215-9. 2. Treatment of idiopathic scoliosis with side-shift therapy: an initial comparison with a brace treatment historical cohort. Eur Spine J. 1999;8(5):406-10. 3. The role of measured resistance exercises in adolescent scoliosis. Orthopedics. 2003 Feb;26(2):167-71; 4. Incidence of curvature progression in idiopathic scoliosis patients treated with scoliosis in-patient rehabilitation (SIR): an age- and sexmatched controlled study. Pediatr Rehabil. 2003 Jan-Mar;6(1):23-30. 5. Regression of juvenile idiopathic scoliosis. Exp Mol Pathol. 2003 Jun;74(3):326-35. 6. Scoliosis Reduction Utilizing an Exercise JVSR May 2001 4, (2) :31-36 7 . Scoliosis treatment using a combination of manipulative and rehabilitative therapy: a retrospective case series. BMC Musculoskelet Disord. 2004 Sep 14;5(1):32.